

Operative Management of Acquired Thoracic Dystrophy in Adults After Open Pectus Excavatum Repair

Dawn E. Jaroszewski, MD, David M. Notrica, MD, Lisa E. McMahan, MD, Fayaz A. Hakim, MBBS, Jesse J. Lackey, CSFA, CST, James F. Gruden, MD, D. Eric Steidley, MD, Kevin N. Johnson, MD, and Farouk Mookadam, MB, BCh

Division of Cardiovascular and Thoracic Surgery, Department of Radiology, and Division of Cardiovascular Diseases, Mayo Clinic Hospital, Phoenix; Department of Surgery, Phoenix Children's Hospital, Phoenix; and Division of Cardiovascular Diseases, Mayo Clinic, Scottsdale, Arizona

Background. In young children, acquired thoracic dystrophy (ATD) is associated with extensive resection of cartilage, often during open pectus excavatum (PE) repair. Progressive dyspnea or exercise intolerance may develop in these patients secondary to cardiac compression or restrictive pulmonary function. Surgical treatment of ATD by attempting to increase the overall thoracic volume has been controversial. We describe our experience with adults presenting for surgical correction of ATD.

Methods. A retrospective medical record review was performed for all patients with ATD presenting for surgical evaluation from December 2010 through February 2013.

Results. Ten adult male patients were evaluated for treatment of ATD after an open Ravitch procedure for PE. Nine patients, whose mean age was 34 years (range, 21-42 years), elected to proceed with surgical treatment. The mean age of the initial repair was 3.7 years. Extensive reconstruction, chest wall expansion, and placement of

stainless steel support bars and titanium plating were performed in all patients. Eight patients had minor complications, and major complications occurred in 3 patients. Respiratory failure with prolonged ventilator support occurred in 3 patients. There were no reoperations or deaths. At mean follow-up of 16 months (range, 6-31 months), all patients subjectively reported improvement in their ability to exercise and in their symptoms, including dyspnea with exertion.

Conclusions. ATD may be associated with early childhood Ravitch repair. Adults may present with disabling symptoms related to cardiac compression and restrictive pulmonary function. Reconstruction with sternal elevation and expansion of the anterior chest subjectively improves symptoms.

(Ann Thorac Surg 2014;97:1764-70)

© 2014 by The Society of Thoracic Surgeons

Early aggressive open repair of pectus excavatum (PE) in young children (before the age of 7 years) using the Ravitch technique or other modified open repair technique has resulted in the development of a hypoplastic abnormally developed thorax in some patients (Fig 1) [1-3]. Acquired thoracic dystrophy (ATD) is thought to occur after extensive resection of rib cartilage in young children during PE repair [2, 3]. Damage to or resection of the cartilage growth plates subsequently prevents normal growth and maturity of the bony chest wall. Progressive dyspnea and exercise intolerance secondary to cardiac compression and restrictive pulmonary function may develop in these patients [1, 3-5]. Surgical treatment of ATD, which attempts to increase the overall thoracic volume, has been controversial [6-12]. Reconstructive techniques have been described to treat this disorder in children and often involve staged procedures that allow

for progressive chest expansion as the children grow [9, 10, 12]. ATD is rare in adults, and treatment is primarily aimed at decreasing symptoms by relieving cardiac compression and increasing thoracic volume. Long-term chest wall stability and healing are concerns. We describe our experience with adults presenting for surgical correction of ATD.

Patients and Methods

Patients

Patients presented to the Division of Cardiothoracic Surgery, Mayo Clinic in Arizona in conjunction with our chest wall reconstruction program. Mayo Clinic Institutional Review Board approval was obtained for a retrospective review of all patients presenting for treatment of ATD from December 2010 through February 2013. All patients were identified and diagnosed as having ATD by a history of a previous Ravitch-type open procedure for correction of PE at a young age, with subsequent abnormal chest wall growth and restriction. Operative records for the childhood operations were not available in

Accepted for publication Jan 14, 2014.

Address correspondence to Dr Jaroszewski, Division of Cardiovascular and Thoracic Surgery, Mayo Clinic Hospital, 5777 E Mayo Blvd, Phoenix, AZ 85054; e-mail: jaroszewski.dawn@mayo.edu.

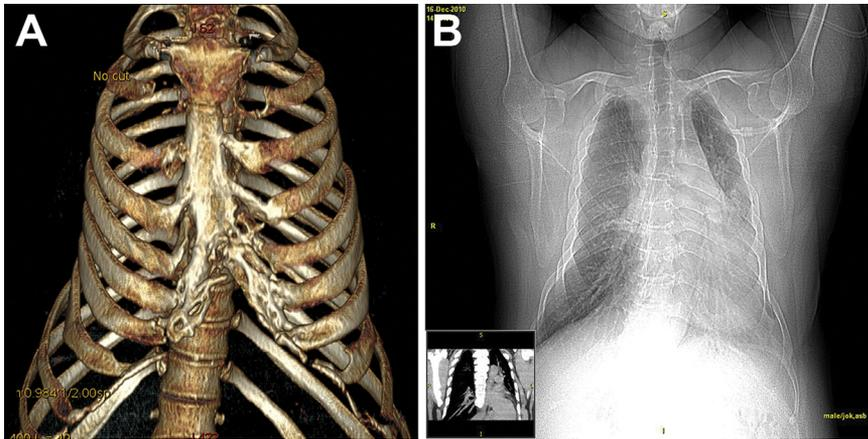

Fig 1. (A) Three-dimensional computed tomographic image of a 42-year-old male patient with acquired thoracic dystrophy (ATD). (B) Chest roentgenogram and computed tomographic scan of same patient with ATD demonstrating restricted thoracic space and left-sided cardiac displacement.

the majority of patients. Thus precise details of surgical procedures and extent of cartilage resection previously performed could not be analyzed. All patients had undergone a medical evaluation, including at least 2 of the following: computed tomography or magnetic resonance imaging of the chest, cardiopulmonary exercise testing (CPET), echocardiography, pulmonary function testing, and cardiac catheterization. Cardiopulmonary exercise stress testing was performed using a standard bicycle ergometer with an incremental 25 W/min protocol. Patients who showed evidence of cardiac limitation underwent preoperative echocardiographic assessment. Intraoperative transesophageal echocardiography was performed in all patients, and images for 7 of the 9 patients were available for review and analysis by 2 separate cardiologists. Statistical analysis was performed for

preoperative and postoperative echocardiographic variables using a paired *t* test and sign test.

Operative Procedure

A cardiac-certified anesthesiologist and cardiac operating room team took part in all procedures. All patients had thoracic epidural anesthesia preoperatively and received 0.2% ropivacaine or 0.25% bupivacaine. Narcotic agents were used during the operation and for postoperative pain control. Intraoperative transesophageal echocardiography was performed throughout the procedure. Arterial blood pressure monitoring was performed in all patients, and central venous access was established if needed.

Patients were positioned supine with 2 rolls placed vertically along the paraspinous area. Arms were tucked at

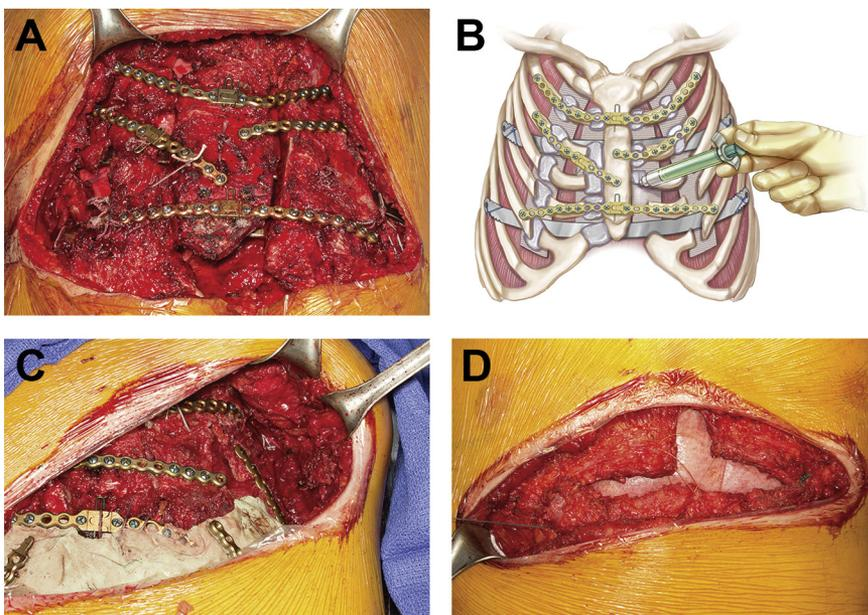

Fig 2. (A) Intraoperative chest wall reconstruction using bridging spaces created between osteotomy sites to increase overall dimensions of anterior chest in both anteroposterior and lateral aspects. Titanium plating was then used to plate across, stabilize, and secure to adjacent chest wall and sternum. (B) Polyglactin 910 mesh was attached posteriorly to bridging gaps in a sling-type fashion and bone graft paste was injected into space. (C) Large bony defect was covered and filled with antibiotic-impregnated Palacos polymethyl methacrylate (PMMA). PMMA was fashioned to fit chest wall defect with overlap of chest wall borders and molded to fit within defect borders. Titanium plating was compressed into PMMA before hardening and screw placed to plate across, stabilize, and secure to ribs and peristernal attachments. This plating was also used across the PMMA implant to stabilize to chest wall. (D) Pectoral and rectus abdominis muscles were then brought back across chest and secured to midline and lower chest wall using nonabsorbable braided suture.

Table 1. Preoperative Characteristics of Patients With Acquired Thoracic Dystrophy

Characteristic	Mean	Range
Age at initial Ravitch procedure (y)	3.7	4-6
Age of ARD reconstruction procedure (y)	34	22-42
Preoperative pulmonary function test results (% of predicted normal value)		
FVC	50	22%-50 %
FEV ₁	51	22%-52 %
MVV	53	21%-61%
Recurrent pectus excavatum index	4.26	2.8-7.0
Functional capacity	< 75% predicted	< 50% to < 75% predicted
VO ₂ at anaerobic threshold	< 40% predicted	< 30% to < 50% predicted

ARD = acute respiratory distress syndrome; FEV₁ = forced expiratory volume in 1 second; FVC = forced vital capacity; MVV = maximum voluntary ventilation; VO₂ = oxygen consumption.

the sides. Prophylactic cephazolin was administered intravenously before the skin incision. Chlorhexidine gluconate (ChlorPrep; CareFusion, Leawood, KS) was applied to the entire anterior thorax, anterior axillary space, and abdomen. Sterile draping was placed to allow for complete exposure of the thorax and axilla. An antimicrobial drape (3M Ioban 2 Antimicrobial Incise Drape; 3M, Minneapolis, MN) was applied to secure the position of the towels.

Incisions were made using the scar from the previous open PE repair and were extended when necessary. Dissection down to the bony chest wall and elevation of the pectoral muscles bilaterally were performed. The upper portion of the rectus abdominis muscle was also freed from the lower chest wall inferiorly. After the muscle was elevated from the chest wall, the extent of the deformity was evaluated.

The objectives for repair were both correction of the recurrent PE depression by anterior elevation of the chest wall defect and expansion of overall chest volume. Because of significant scar tissue and fixed bony deformities, multiple transverse rib osteotomies, both medially at the sternal attachments and laterally, were necessary.

Once all abnormal ribs and sternocostal sites were cut, the sternum was elevated using a Lorenz bar passer followed by placement of stainless steel bars (Biomet MicroFixation, Jacksonville, FL). The bars were placed through the intercostal spaces in a fashion similar to that used in the Nuss procedure [13, 14], with the bar placed under the sternum and affixed laterally to the ribs. Additional fixation was performed to hold the chest wall in the anterior position. Braided composite suture (FiberWire No. 5; Arthrex, Naples, FL) was used for circumferential attachment of the bars to the sternum and lateral ribs at multiple sites bilaterally.

Bridging spaces between the medial sternum and the lateral rib/cartilage were created between osteotomy sites to increase the overall dimensions of the anterior chest in both the anteroposterior and lateral aspects. Titanium plating (Synthes, West Chester, PA) was then used to plate across, stabilize, and secure to adjacent chest wall and sternum (Fig 2A). The sternal osteotomy site of the anteriorly elevated sternum was also plated with titanium

sternal plate. Polyglactin 910 woven mesh (Vicryl; Ethicon, Somerville, NJ) was attached posteriorly as vertical strips to bridge the gaps and allow a platform to contain graft. Bone graft paste (Grafton Demineralized Bone Matrix; BioHorizons USA, Birmingham, AL) was injected into the spaces (Fig 2B).

In 1 patient, there was a large area of absent bony chest wall with lung herniation that was felt to be significant



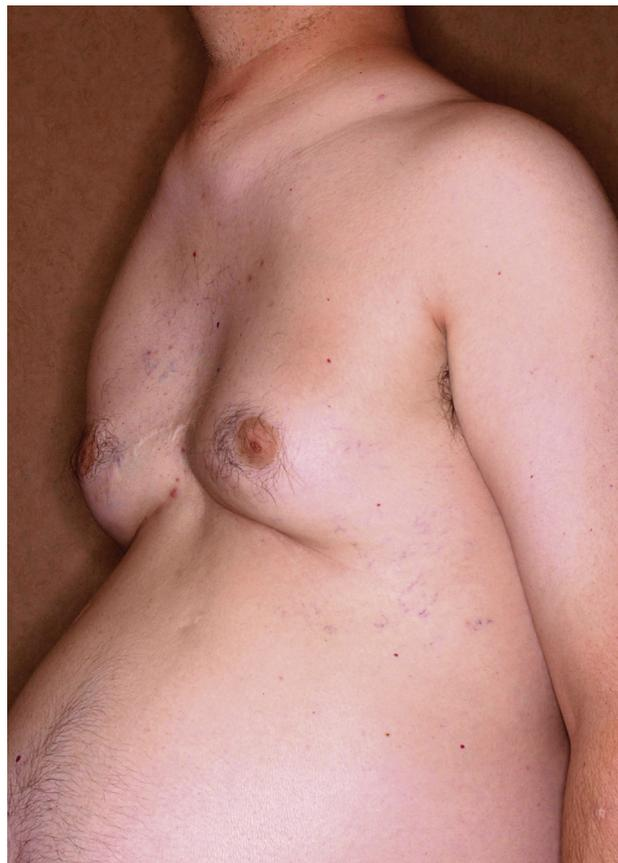

Fig 3. Patient with acquired thoracic dystrophy. Note thoracic hypoplasia and abnormal thoracic inlet with prominent clavicle and manubrium.

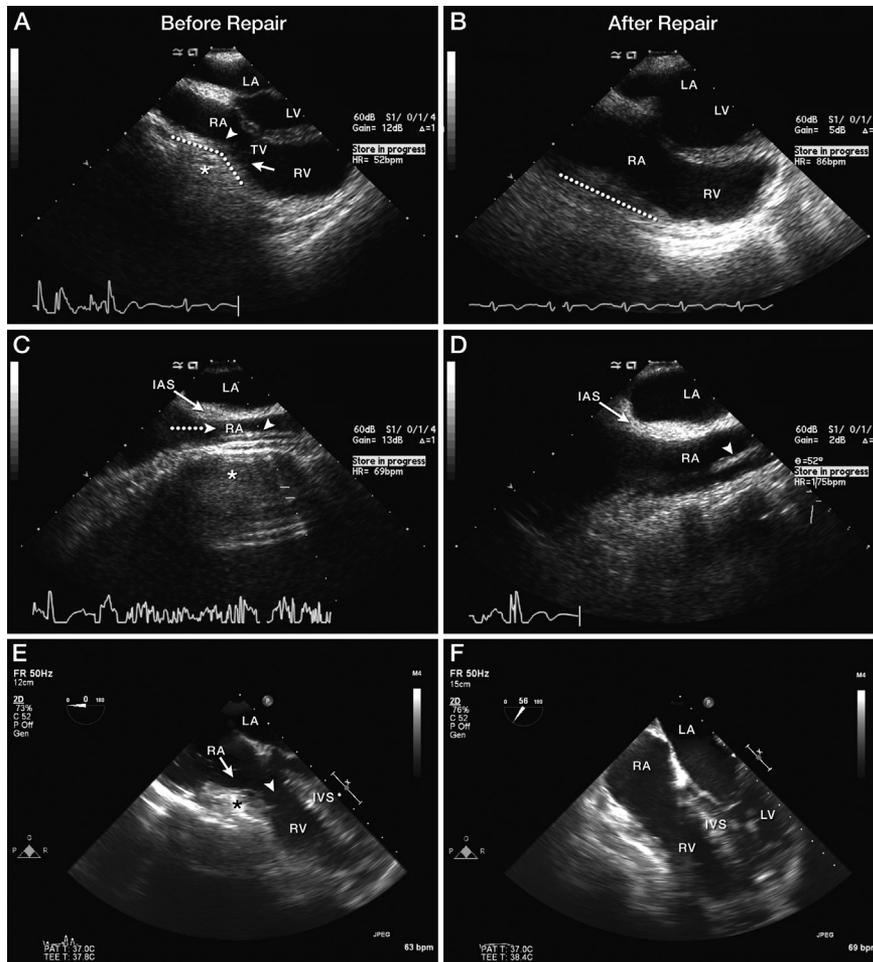

Fig 4. Intraoperative transesophageal echocardiography was performed both after induction of anesthesia and at completion of surgical correction with confirmation of relief of cardiac compression. (A) Preoperative midesophageal (ME) 4-chamber transesophageal echocardiographic view showing compression of right atrium (RA) (arrowhead) and right ventricle (RV) (arrow) caused by the pectus excavatum (PE) (asterisk). The dotted lines mark the PE angle. (B) Postoperative ME 4-chamber transesophageal echocardiographic view of the same patient showing considerable relief of right atrial and right ventricular compression. (C) Preoperative ME transesophageal echocardiographic view at level of interatrial septum (IAS) showing marked compression of RA (dotted arrow) caused by PE (asterisk). Swan-Ganz catheter can be seen in RA (arrowhead). (D) Postoperative ME 4-chamber transesophageal echocardiographic view at level of IAS showing relief of compression after surgical treatment of PE. Swan-Ganz catheter can be seen in RA (arrowhead). (E) Preoperative transesophageal echocardiographic ME view showing marked RA (arrow) and basal RV (arrowhead) compression by PE (asterisk). (F) Postoperative transesophageal echocardiographic ME view showing relief of RA and RV compression after surgical treatment of PE. (TV = tricuspid valve.)

enough to require the defect be filled. To enhance stability, antibiotic-impregnated (1 g each of vancomycin, tobramycin, and cefazolin) bone cement (Palacos polymethyl methacrylate [PMMA] bone cement; Zimmer Surgical, Dover, OH) was mixed and allowed to harden for 2 minutes. While still malleable, the bone cement mixture was fashioned to fit into the chest wall defect with overlap of the bordering bony structures (“molding”). Titanium plating was compressed into the PMMA before it completely hardened. It was then removed and allowed to completely mature for another 20 minutes. The hardened implant was placed into the defect and attached to the sternum and lateral ribs. Titanium plating (Synthes) was then used to plate across, stabilize, and secure the implant to adjacent chest wall and sternum. Drill holes were made to allow screws of sufficient length to be placed, incorporating both the PMMA and underlying bony support structures (Fig 2C). Biological mesh sheeting was then placed across the chest wall in the majority of patients to cover the reconstruction completely and was secured to the bony structures with polyglactin 910 suture. The pectoral and rectus abdominis muscles were then brought back across the chest and

secured to the midline and lower chest wall using nonabsorbable braided suture (Ethibond; Ethicon) (Fig 2D). Drains were left under the muscle flaps and removed when output was less than 30 mL/24 h. Chest tubes were placed bilaterally and the incisions were closed with layered absorbable suture.

Results

Ten adult male patients were diagnosed with and evaluated for ATD during this period. An extensive discussion regarding the risks of surgical intervention was undertaken with each patient. One patient elected not to proceed with an operation. Nine underwent surgical correction of their ATD. Patient characteristics are listed in Table 1. The mean age at which the initial Ravitch procedure was performed was 3.7 years (range, 4–6 years). At the time of surgical reconstruction for their ATD, the mean age was 34 years (range, 22–42 years), with a recurrent PE Haller severity index of 4.26 (range, 2.8–7.0). Because of the severe chest deformity and hypoplasia, there was not a clear correlation between the Haller index and severity of the deformity. All patients

Table 2. Preoperative and Postoperative Transesophageal Echocardiographic Characteristics of Patients With Thoracic Dystrophy Who Underwent Surgical Pectus Correction

Variable	Overall Mean \pm SD (n = 7)	Paired <i>t</i> Test <i>p</i> Value	Overall Median (range) (n = 7)	Sign Test <i>p</i> Value
Age (y)	35.14 \pm 7.60		39.0 (22.0-42.0)	
RVSP (mm Hg)	23.57 \pm 1.62		24.0 (22.0-26.0)	
RVEF (%)				
Preoperative	38.86 \pm 8.65		36 (28.0-52.0)	
Postoperative	51.14 \pm 5.55		50 (46.0-61.0)	
Difference	12.29 \pm 10.29	.02	10 (2.0-26.0)	.02
RADD (mm)				
Preoperative	2.71 \pm 0.74		2.7 (1.8-3.6)	
Postoperative	3.29 \pm 0.59		3.0 (2.6-4.2)	
Difference	0.57 \pm 0.35	.00	0.6 (0.1-1.2)	.02
RVDD (mm)				
Preoperative	1.94 \pm 0.73		1.8 (0.8-2.8)	
Postoperative	2.44 \pm 0.54		2.5 (1.5-3.2)	
Difference	0.50 \pm 0.43	.02	0.4 (0.0-1.3)	.03
RAEDV (cm ³)				
Preoperative	13.00 \pm 1.83		13.0 (10.0-15.0)	
Postoperative	15.00 \pm 1.15		15.0 (13.0-16.0)	
Difference	2.00 \pm 1.63	.02	2.0 (0.0-5.0)	.03

RADD = right atrial diastolic dimension; RAEDV = right atrial end-diastolic volume; RVDD = right ventricular diastolic dimension; RVEF = right ventricular ejection fraction; RVSP = right ventricular systolic pressure.

reported symptoms of dyspnea with even minimal exertion as well as exercise intolerance (often interfering with activities of daily living). One patient required oxygen supplementation (2-4 L/min) for ambulation. Pulmonary functions were generally consistent with severe restrictive disease. Appearance on physical examination was consistent with thoracic hypoplasia and included an abnormal thoracic inlet with prominent clavicle and manubrium (Fig 3). A small, deformed, and rigidly immobile anterior chest wall with primary diaphragmatic breathing was uniformly present. All patients had scars from previous Ravitch-type procedures for PE deformity performed in early childhood. One patient had undergone a second operative attempt at correction. Computed tomography or magnetic resonance imaging of the chest was consistent with small hypoplastic chest walls, narrow anteroposterior diameters, and compression or displacement (or both) of the heart into the left thorax (Fig 1). Some level of recurrent PE deformity was seen in all patients. Intraoperative transesophageal echocardiography was performed both after induction of anesthesia and at completion of surgical correction, with confirmation of relief of cardiac compression (Fig 4). Preoperative functional assessment with CPET confirmed extensive functional limitations related to both respiratory and cardiac aspects. All patients tested had exercise capacity less than 75% of that predicted for their age and sex, and 3 of 9 had functional capacity less than 50% of predicted. Preoperative and postoperative echocardiographic results are presented in Table 2.

Nine patients had surgical correction (Table 3). All patients underwent release of the sternum from the

lateral scar tissue and calcified costosternal attachments. All but 1 patient had abnormal lateralized attachment of these muscles, and advancement flaps were necessary to allow closure and reattachment to the lower chest wall. Multiple vertical osteotomies of the anterolateral chest wall were made, and at least 2 stainless steel support bars (1 patient had 3 support bars) were placed behind the sternum through intercostal incisions. In 1 patient, a large portion of the anterior bony chest wall was absent. Reconstruction of the absent segment using MMR was performed as described in the Methods section. The mean bar length was 11.5 inches. All patients had plating of the anterior chest with titanium plating. Biological mesh sheeting (7 patients—XCM Biologic Tissue Matrix, Synthes; 1 patient—AlloDerm Tissue Matrix, LifeCell, Bridgewater, NJ) was then placed across the chest wall to cover the reconstruction completely and was secured to the bony structures with polyglactin 910 suture. Operative time was a median of 358 minutes (range, 246-526 minutes). Estimated blood loss was a median of 700 mL (range, 400-1,000 mL).

Serious complications included prolonged intubation (3 patients) with subsequent temporary tracheostomy (2 patients) and vasodilatory shock (2 patients) with right-sided heart failure (2 patients) requiring vasopressor and inotropic support. Table 4 summarizes major and minor complications. Two patients with prolonged respiratory failure had evidence of pneumonia that was treated with antibiotic therapy. There were no short- or long-term wound infections. No bar migrations, evidence of chest wall instability, or malunion has occurred. Hospitalization was a mean of 10.8 days (median, 8 days;

Table 3. Patient Operative and Hospitalization Information

Patient No.	Age (y)	Operative Time (min)	Estimated Blood Loss, mL	No. of Support Bars	Mean Length of Support Bars (inches)	Sternal and Anterior Expansion Plating	Mesh Coverage	Prosthetic Reconstruction	ICU Time (d)	Length of Stay (d)
1	34	246	600	3	11.5	Yes	AlloDerm ^a	None	2	7
2	42	438	600	2	10.0	Yes	XCM ^b	None	18	24
3	22	395	400	2	10.5	Yes	XCM	None	5	9
4	30	317	750	2	12.0	Yes	XCM	None	2	6
5	21	307	1,000	2	11.5	Yes	XCM	None	3	8
6	41	358	700	2	11.5	Yes	None	None	15	21
7	39	316	700	2	12.0	Yes	XCM	None	2	7
8	31	526	600	2	11.5	Yes	XCM	PMMA	6	9
9	41	403	700	2	11.5	Yes	XCM	None	2	6

^a AlloDerm LifeCell Tissue Matrix, LifeCell. Bridgewater, NJ. ^b Synthes XCM Biologic Tissue Matrix, Synthes, West Chester, PA.

ICU = intensive care unit; PMMA = polymethyl methacrylate.

range, 6–24 days), with mean intensive care time of 6 days (median, 3 days; range, 2–18 days). No deaths occurred. Mean follow-up was 16 months (median, 13.4 months; range, 6–31 months). All patients reported a subjective improvement in preoperative symptoms and ability to exercise. Intraoperative transesophageal echocardiography showed significant improvement in the right ventricular chamber size and ejection function in all patients (Table 2). Only 2 patients underwent postoperative testing at follow-up of more than 1 year after surgery. These included pulmonary function tests and CPET. The results did not show a notable improvement despite the patient’s subjective observance of symptomatic improvement. No patients had reoperation or removal of their stainless steel support bars. Bar removal is planned for 3 to 4 years from the date of operation.

Table 4. Major and Minor Complications Occurring After Reconstructive Operations for Acquired Thoracic Dystrophy

Complication	No. of Patients
Major	
Prolonged respiratory failure requiring ventilator support	3
Tracheostomy for ventilator weaning	2
Ventricular fibrillation	1
Right-sided heart failure requiring inotropic support	2
Vasodilatory shock requiring vasopressor support	3
Minor	
Anemia requiring transfusion	5
Pneumonia	4
Urinary retention	1
Ileus/severe constipation	2
Deep venous thrombosis without embolism	1
Pulmonary edema	8
Renal insufficiency	2

Comment

ATD occurs when thoracic chest growth is affected by an extensive early open PE repair [1–3]. A small percentage of these patients with hypoplastic abnormally developed thoraxes present as adults with progressive dyspnea and exercise intolerance secondary to cardiac compression and restrictive pulmonary function [1, 3–5]. Although surgical treatment of ATD has been reported in children, experience in the adult population is limited [6–12]. Our reconstruction efforts focused primarily on decreasing cardiac compression and secondarily on increasing overall thoracic volume. The technique of lateral thoracic expansion was described by Davis and colleagues [9] in Jeune’s syndrome, with healing documented. Despite anterior elevation of the chest wall, the percentage of increased overall thoracic space is limited unless expansion gaps are created. Long-term chest wall stability and healing of the separated sternum and multiple rib bridges in the adult are a concern. The addition of bone graft to these spaces may improve healing. The durability of the repair after removal of sternal support bars and the risk of PE recurrence are unknown.

In pediatric patients, improvement in pulmonary function after repair has been demonstrated [7, 12]. Our patients reported subjective improvement in their symptoms and ability to perform exercise. However, limited postoperative evaluations using pulmonary function testing and CPET have not objectively demonstrated improvement. Weber and Kurkchubasche [7] also noted some patients who had no improvement in pulmonary function at 24 months despite improved exercise tolerance. Radiographically and echocardiographically, overall chest volume improved (Fig 5) and cardiac compression was relieved, with improved ventricular size and function. We hypothesize that our patients benefited from surgical repair by increased cardiac output after relief of compression. All patients reported subjective improvement in their symptoms and ability to perform exercise. Although not cosmetically “normal,” patients were satisfied with their overall results and felt they were significantly

Fig 5. Computed tomographic axial images of a patient with acquired thoracic dystrophy (ATD) (A) before and (B) after reconstructive surgical intervention.



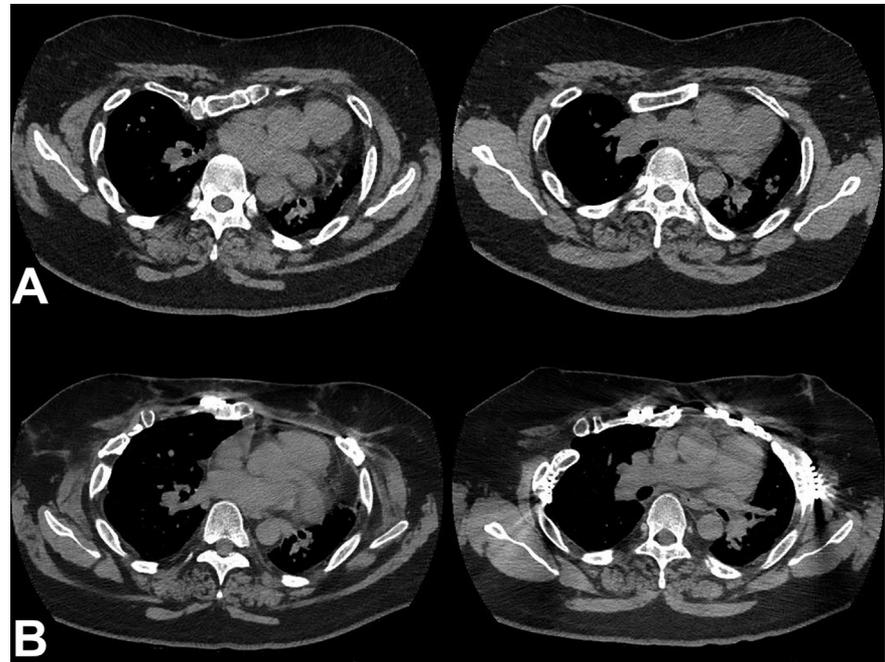

improved from preoperative levels. There were no long-term objective measures of patient improvement performed.

This series reviews our experience with adults presenting for surgical correction of ATD. Within the limitations of small numbers, retrospective evaluation, and limited follow-up, subjective improvement in clinical symptoms is suggested. Radiographically, cardiac compression appears to be relieved. Although these were complex procedures with numerous potential complications, the majority of patients were able to undergo successful repair without mortality or persistent complications. The long-term durability and results remain to be assessed.

In conclusion, although rare, ATD can occur after early Ravitch repair, and adult patients may present with disabling symptoms related to cardiac compression and restrictive pulmonary function. Reconstruction with anterior sternal elevation and expansion of the anterior chest can be safely performed. This improvement of overall thoracic space may improve symptoms and patient quality of life, although definitive evidence for physiologic improvement is lacking.

References

- Haller JA Jr, Colombani PM, Humphries CT, et al. Chest wall constriction after too extensive and too early operations for pectus excavatum. *Ann Thorac Surg* 1996;61:1618-24; discussion 1625.
- Actis Dato GM, Cavaglia M, Actis Dato A, et al. Too large resection of pectus excavatum in young patients: a reason to worry? *Ann Thorac Surg* 1996;62:1242-3.
- Robicsek F, Fokin AA. How not to do it: restrictive thoracic dystrophy after pectus excavatum repair. *Interact Cardiovasc Thorac Surg* 2004;3:566-8.
- Jeune M, Beraud C, Carron R. [Asphyxiating thoracic dystrophy with familial characteristics]. [Article in French] *Arch Fr Pediatr* 1955;12:886-91.
- Chen CH, Liu HC, Hung TT. Restrictive chest wall deformity as a complication of surgical repair for pectus excavatum. *Ann Thorac Surg* 2010;89:599-601.
- Waldhausen JH, Redding GJ, Song KM. Vertical expandable prosthetic titanium rib for thoracic insufficiency syndrome: a new method to treat an old problem. *J Pediatr Surg* 2007;42:76-80.
- Weber TR, Kurkchubasche AG. Operative management of asphyxiating thoracic dystrophy after pectus repair. *J Pediatr Surg* 1998;33:262-5.
- Aronson DC, Van Nierop JC, Taminiau A, et al. Homologous bone graft for expansion thoracoplasty in Jeune's asphyxiating thoracic dystrophy. *J Pediatr Surg* 1999;34:500-3.
- Davis JT, Long FR, Adler BH, et al. Lateral thoracic expansion for Jeune syndrome: evidence of rib healing and new bone formation. *Ann Thorac Surg* 2004;77:445-8.
- Kaddoura IL, Obeid MY, Mroueh SM, et al. Dynamic thoracoplasty for asphyxiating thoracic dystrophy. *Ann Thorac Surg* 2001;72:1755-8.
- Robicsek F. Innovative single-stage repair of severe asymmetric pectus excavatum defects. *Ann Thorac Surg* 2005;80:2419.
- Weber TR. Further experience with the operative management of asphyxiating thoracic dystrophy after pectus repair. *J Pediatr Surg* 2005;40:170-3.
- Kelly RE, Goretsky MJ, Obermeyer R, et al. Twenty-one years of experience with minimally invasive repair of pectus excavatum by the Nuss procedure in 1215 patients. *Ann Surg* 2010;252:1072-81.
- Nuss D, Kelly RE Jr, Croitoru DP, et al. A 10-year review of a minimally invasive technique for the correction of pectus excavatum. *J Pediatr Surg* 1998;33:545-52.